

# TABLE OF CONTENTS



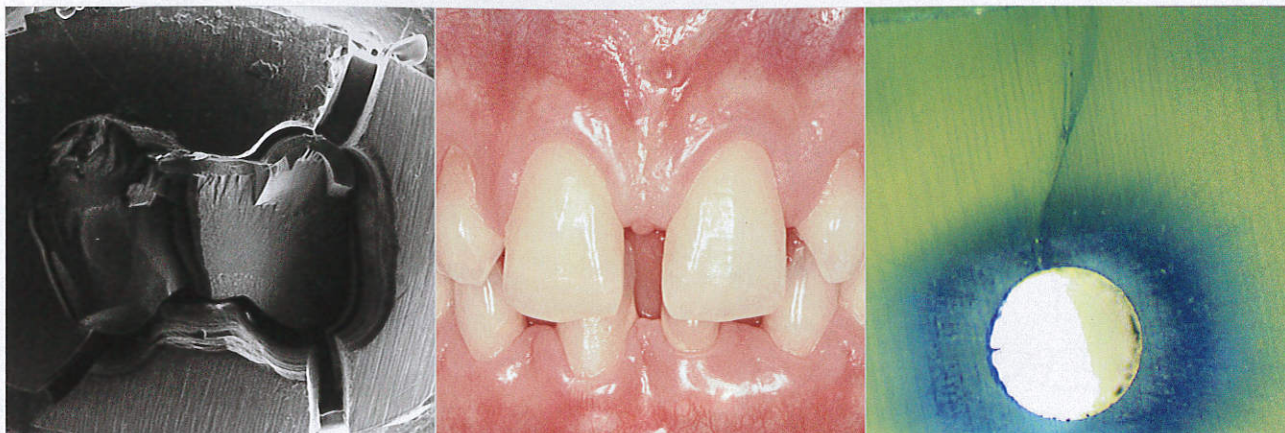

## EDITORIAL

- 95** Wide multidisciplinary rather than narrow subspecialty  
*Liran Levin*

### Restorative Dentistry

- 97** Fracture resistance of endodontically treated teeth without ferrule using a novel H-shaped short post  
*Patrick R. Schmidlin/Bogna Stawarczyk/Danielle DeAbreu/Andreas Bindl/Andreas Ender/Ionut P. Ichim*
- 111** An interdisciplinary noninvasive all-ceramic treatment concept for nonsyndromic oligodontia in adolescence  
*Christian F. Selz/Britta A. Jung/Petra C. Guess*

### Endodontics

## TRANSLATED PAPER

- 119** Minimally invasive endodontics  
*Sebastian Bürklein/Edgar Schäfer*

### Periodontology

## INVITED REVIEW

- 125** Adult stem cells in the use of jaw bone regeneration: Current and prospective research  
*Hadar Zigdon-Giladi/Nizar Khoury/Ayelet Evron*
- 133** Water jet with adjunct chlorhexidine gel for nonsurgical treatment of peri-implantitis  
*Liran Levin/Shai Frankenthal/Livia Joseph/Doron Rozitsky/Guy Levi/Eli E. Machtei*



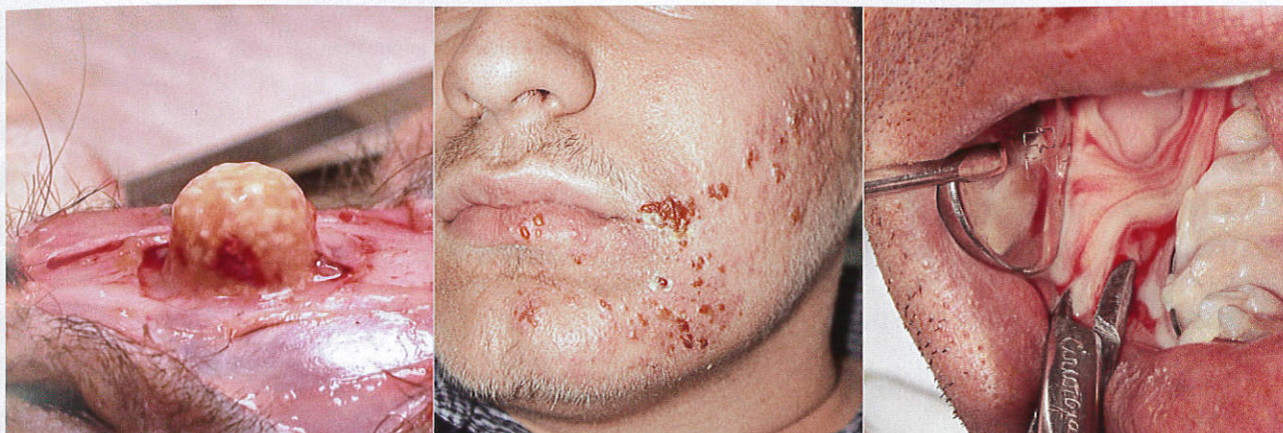

**139** Connective tissue graft combined with autogenous bone graft in the treatment of peri-implant soft and hard tissue defect

*Tatjana Miranda Deliberador/Juliana Souza Vieira/Rodrigo Bonacin/Carmen L. Mueller Storrer/  
Felipe Rychuv Santos/Allan Fernando Giovanini*

Oral Surgery

**145** Facial skin fistula as a postoperative complication related to maxillary sinus grafting: A case report

*Jong Seok Park/Bong Chul Kim/Boyoung Choi/Jun Lee*

**149** Antibiotic prophylaxis for third molar extraction in healthy patients: Current scientific evidence

*Willian Caetano Rodrigues/Roberta Okamoto/Eduardo Piza Pellizzer/Ana Cláudia Nazareno dos Anjos Carrijo/  
Rafael Santiago de Almeida/Willian Morais de Melo*

Oral Medicine

**163** Rare involvement of herpes zoster in the mandibular branch of the trigeminal nerve: A case report and review of the literature

*Aydin Keskinruzgar/Mehmet Demirkol/Bilal Ege/M. Hamdi Aras/Sinan Ay*

Radiology/Imaging

**171** Assessment of the soft tissue volumetric changes following acellular dermal matrix grafts with cone beam computerized tomography

*Seda Ozturan/Haluk Oztunc/Burcu Keles Evlice*

- 92** Imprint
- 180** Meetings